

SPECIAL TOPIC

A Comprehensive Review of Medicinal Leeches in Plastic and Reconstructive Surgery

Paige N. Hackenberger, BBA* Jeffrey E. Janis, MD, FACS† **Summary:** Medicinal leeches are a US Food and Drug Administration-approved treatment for venous congestion in graft tissue to promote healing and can serve as a nonsurgical option for plastic surgery patients with concern for tissue compromise. Although there is a wealth of documentation on medicinal leech therapy, the surgical space currently lacks an updated summary of proper indications, use, and risks as they pertain to plastic surgical patients. The purpose of this article is to provide a platform for understanding the recent literature as it relates to reconstruction to improve understanding of indications and necessary considerations in using hirudotherapy. Topics examined include basics of hirudotherapy, indications in plastic surgery, implementation (leech application, number and duration of therapy, and removal), risks (infection and bleeding), and alternative treatments. The evidence provided will aid in physician understanding and implementation, patient counseling, and the informed consent process. (*Plast Reconstr Surg Glob Open 2019;7:e2555; doi: 10.1097/GOX.00000000002555; Published online 26 December 2019.*)

BACKGROUND

Hirudotherapy, the use of leeches for medicinal purposes, dates back to ancient medicinal practices of various cultures as a method of balancing "biological humors" believed to contribute to poor health.¹⁻⁴ Since that time, a developing understanding of the mechanisms of action underlying the therapeutic advantages has expanded the scope of hirudotherapy to include treatment of osteoarthritis, autoimmune disease, cardiovascular disease, cancer, and complications of diabetes.^{1,2,5} The approval of leeches as a medical device in 2004 by the US Food and Drug Administration (FDA) further supports the expanding understanding around practical roles of medicinal leeches.⁶

Within plastic and reconstructive surgery, the predominant role of leeches is to relieve venous congestion in compromised flaps. In the postoperative period, flap success is reliant on effective monitoring for vascular compromise, with venous thrombosis described as both the most likely and quickly damaging event.⁷ Clinical signs of venous congestion include tissue with cyanotic/dusky coloration, increased turgor, cool tactile temperature, brisk capillary refill, and rapid dermal bleeding (Fig. 1).^{8,9}

From the *The Ohio State University College of Medicine, Columbus, Ohio; and †Department of Plastic Surgery, The Ohio State University Wexner Medical Center, Columbus, Ohio.

Received for publication October 4, 2019; accepted October 9, 2019. Copyright © 2019 The Authors. Published by Wolters Kluwer Health, Inc. on behalf of The American Society of Plastic Surgeons. This is an open access article distributed under the Creative Commons Attribution License 4.0 (CCBY), which permits unrestricted use, distribution, and reproduction in any medium, provided the original work is properly cited.

DOI: 10.1097/GOX.00000000002555

Although much is understood about medicinal leeches, the paucity of randomized control trials and evolving risk-benefit profile, including the emergence of leech-associated multidrug-resistant infectious organisms, has led to both a lack of education and confidence among plastic surgeons and trainees as it pertains to incorporating hirudotherapy into postoperative treatment decision sets. This in turn precludes adequate counseling for patients in cases which may benefit from medical leech therapy as a salvage strategy when first-line treatments and interventions are not successful.

MECHANISM OF ACTION

Leech therapy works by simultaneously alleviating tissue capillary pressure and promoting local anticoagulation through 3 general mechanisms of action: active suction, secretion of vasoactive substances such as hirudin, and passive oozing of blood through bite wounds after leech removal.

The salivary glands of leeches emit many biologically active substances with anticoagulant, thrombin regulatory, anti-inflammatory, analgesic, platelet inhibitory, extracellular matrix degradative, and antimicrobial properties (Table 1). The most common and well studied of these substances is the natural thrombin inhibitor, hirudin.^{1,10,11} Recent studies by Müller et al have developed a greater understanding of unique variations in components of leech saliva, termed hirudin-like factors, which promote local anticoagulation in the surrounding tissues and contribute to ongoing blood removal and thrombolysis.^{10,12}

Disclosure: Dr. Janis receives royalties from Thieme Publishing. Paige Hackenberger has no financial disclosures.

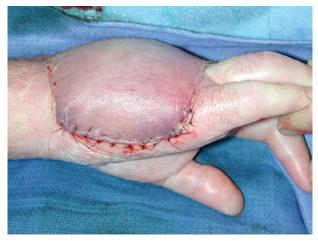

Fig. 1. Local flap indicating signs of venous congestion.

Table 1. Biologically Active Substances in Leech Saliva^{2,11}

Mechanism of Action	Substances
Anticoagulation and	Hirudin, bufrudin, gelin, lefaxin,
thrombin regulatory	destabilase, new leech protein-1,
	whitide, whitmanin
Anti-inflammatory and	Antistasis, hirustasin, ghilatens, eglin
analgesic	C, leech-derived tryptase inhibitor,
Ŭ	complement C1 inhibitor, guamerin,
	piguamerin, carboxypeptidase
	inhibitor, bdellins, bdellastasin
Platelet inhibition	Saratin, calin, apyrase, decorsin
Extracellular matrix degradation	Hyaluronidase, collagenase
Antimicrobial	Destabilase, chloromycetyn
	theromacin, theromyzin, peptide B

APPLICATIONS TO PLASTIC SURGERY

Prevention of flap necrosis is the most common indication for hirudotherapy in plastic surgery; however, the use of leeches for replantation of digits, lips, ears, nipples, nasal tips, and penises have all been documented.^{2,9,13–16} Flap necrosis secondary to venous congestion can progress within a mere 3 hours, and success of leeching depends on provision of sufficient temporary venous outflow while neovascularization of the flap occurs.^{17–19}

In the most recent systematic review of the success of hirudotherapy in plastic and reconstructive surgery, Whitaker et al demonstrated a total tissue salvage rate of 78%, with only 22% of tissues treated with medical leeches ultimately requiring resection.¹³ Other studies indicate a slightly lower rate of salvage at 60.9%, considering success as no flap loss or partial flap loss not requiring further reconstructive procedures.¹⁴ Figure 2 shows the best practices from the following information.

IMPLEMENTATION

With the increasing evidence to support the use of leeches for the treatment of venous congestion in plastic surgery patients, there remains controversy over the method of application, timing, and duration of treatment necessary to support optimal outcomes for tissue survival. Additionally, institutional logistics must be addressed to ensure proper storage and monitoring of the leeches as well as adequate training and counseling of nursing staff.²⁰

Application

Leeches should be placed in areas of clinically significant venous congestion, which are demarcated by deep cyanosis or violaceous color of the tissue. Leeches attach to their human host via a large caudal sucker and create a Y-shaped bite in the skin via a smaller cephalic sucker during which an anesthetic compound is released, often making the bite painless.^{1,9,21}

Various methods have been described for leech application. Traditionally, they are applied using a 3-mL syringe with the plunger removed, placing the open end over the compromised tissue and waiting until the leech securely attaches to the patient's skin in the desired treatment area.^{22,23} However, this method does not protect against leech migration which often occurs after consuming a complete bloodmeal.²⁴ To prevent this, other methods include the placement of leeches within an aerated plastic cup with a hole cut in the bottom, surrounding the leech with a boundary such as Xeroform or petroleum gauze (which leeches avoid), or even suturing the leech body to the patient.²⁴⁻²⁷

Number and Duration

There exists great variation regarding the number of leeches to apply to congested tissue. This is further complicated by the total area and flap size to be treated. Each applied leech can be expected to consume 5–15 mL of blood during a feeding which may last from 30 to 90 minutes (Fig. 3).^{11,24,28,29} Rothenberger et al observed the most significant improvements in tissue perfusion occur 1 hour after leech application and return to the prehirudotherapy perfusion state by 3 hours after leech application.¹⁵ This was determined through the use of the oxygen to see (O2C) device which assesses blood flow, relative hemoglobin, and oxygen saturation in tissues and may be useful to specifically guide leech therapy decisions on an individual basis, while being less invasive than fluorescein injections which have been used historically.^{15,30}

Published studies range considerably in numbers of leeches applied, ranging from 1 to 5 per treatment, to an area-dependent calculation of 1 leech per 3 cm²; similar variation pertains to frequency of leech application from hourly to daily.^{11,19,29} Leech therapy is ideally continued until flap neovascularization, requiring an average of 6–10 days, with an average duration of 4.6 days.^{1,14,31} However, signs of clinical improvement may warrant removal after 48 hours with close monitoring for the need for reapplication based on evolving individual clinical examination.^{29,32}

Removal

It is important during the removal of medicinal leeches to prevent regurgitation of leech digestive tract contents into the wound, as this can lead to infectious complications. Proper removal of leeches should aim to first incapacitate the leech (commonly with a simple saltwater solution) and then combine gentle traction and a

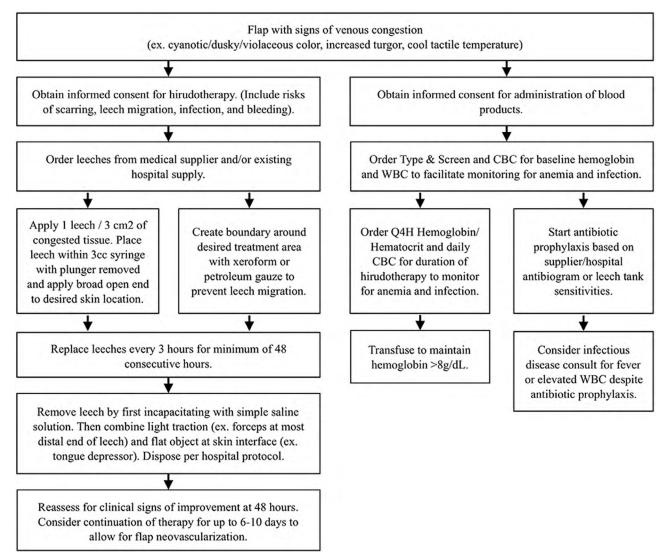

Fig. 2. Recommended best practices for leech therapy on flaps with venous congestion. CBC, complete blood count; Q4H, every four hours; WBC, white blood cell count.

flat object to break suction with the skin attachment (eg, tongue depressor).³³ Leeches without size increase or visible gut peristalsis within 30 minutes after application are

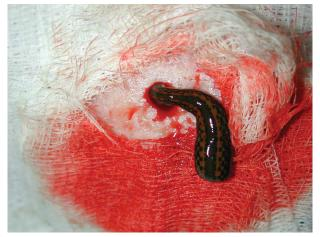

Fig. 3. Leech attached to flap with venous congestion.

likely inactive and should be removed and replaced to facilitate the best outcome. $^{29}\,$

As part of their therapeutic purpose, bite wounds are expected to passively ooze for up to 24 hours after leech removal (Fig. 4); however, bite sites with ongoing bleeding or anemia requiring large transfusion volume can be primarily sutured to promote hemostasis.^{29,34}

RISKS

There are several contraindications as well as complications associated with hirudotherapy treatment. Providers should be familiar with absolute and relative contraindications to treatment with medicinal leeches (Table 2).

The overall complication rate with hirudotherapy is 21.8%.¹³ These vary in likelihood and severity, with localized itching at the bite being the most common (37%–75%), and infection and bleeding posing the greatest risk.^{11,29} Other complications include regional lymphadenitis with subfebrile temperatures, leech migration to

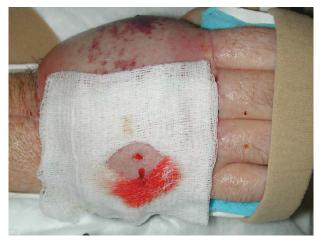

Fig. 4. Leech bite wound with passive oozing.

Comorbid conditions	Anemia
	Hematologic malignancy
	Hemophilia
	Hemorrhagic diathesis
	HIV infection
	Mixed arteriovenous insufficiency
	Unstable medical status
	Cachexia
	Decompensated hepatobiliary disease
	Hypotension
	Sepsis
Medications	Anticoagulant
	Immunosuppressant
	Other vasoactive
Individual factors	Leech allergy
	Leech intolerance
	Pregnancy/lactation
	Propensity for keloid scar formation
	Refusal of blood transfusion
	Refusal of biolog d'allistusion

nontherapeutic sites, bite-associated scarring, psychosis, prerenal azotemia, and pain.^{13,29}

Infection

Leeches rely on a symbiotic relationship with Aeromonas species bacteria such as Aeromonas hydrophila and Aeromonas veronii within their digestive tract to process ingested bloodmeal.³⁶⁻³⁷ This symbiotic relationship portends leeches as vectors for infections in humans, which occurs when these digestive bacteria are injected via saliva or regurgitation at therapeutic bite sites. As a result of this risk, up to 79% of patients receiving hirudotherapy are also started on antibiotic prophylaxis.¹³ Whitaker et al demonstrated that 14.4% of patients receiving medicinal leech therapy contracted an associated infection and that these infections significantly reduced the likelihood of tissue salvage (37.4%) compared to patients without an infection (88.3%).¹³ Aeromonas species account for 88% of leech-associated infections, but recent reports of several other pathogens, including Serratia marcescens, Vibrio fluvialis, various viruses, and emerging multidrug-resistant organisms, have increased the risk profile of leech therapy.^{13,38-41} Third-generation cephalosporins, fluoroquinolones, aminoglycosides, tetracycline, and trimethoprim-sulfamethoxazole are the most effective antibiotics against Aeromonas species and are first line for infection prophylaxis.6,42,43

Due to emergence of resistant organisms, hospitals should conduct regular sampling, culture, and susceptibility indices of leech tank water, which should be used to determine institution-specific chemoprophylaxis measures.⁶ Studies by Litwinowicz and Blaszkowska also suggest prefeeding leeches with appropriate antibiotics as a method by which chemoprophylaxis in patients can be eliminated while still reducing infectious risk to an acceptable level.⁴²

Bleeding

Blood loss during leech therapy can result in iatrogenic anemia necessitating blood transfusion and decreased rates of tissue survival. Whitaker et al demonstrated that 50% of patients receiving hirudotherapy require blood transfusions during treatment, and among patients requiring blood transfusion, tissue salvage rates decline to 82.2% from 91.2%.¹³ The average transfusion requirement for patients undergoing treatment with medicinal leeches ranges from 3 to 6 U of packed red blood cells.^{29,44} To effectively monitor and treat medicinal leech bleeding complications, a complete blood count should be taken before leech treatment and hemoglobin and hematocrit should be checked every 4 hours throughout its duration.^{13,29} Additionally, a type and screen should be kept upto-date, and patients should be transfused to maintain a hemoglobin above 8g/dL throughout therapy.^{13,29}

ALTERNATIVE TREATMENTS

In an attempt to mitigate the risk profile associated with the application of medicinal leeches, several alternatives including both mechanical and chemical approaches have been trialed. To most clearly match the benefits of hirudotherapy, evidence supports alternatives which satisfy 3 main components: suction, chemical anticoagulation, and a surgically created bleeding wound.⁴⁵ Attempts at creation of devices to replace medicinal leeches date back to the early 1800s, but modern approaches have included anticoagulation via surface irrigation, turbulence irrigation, subcutaneous injection, and disk agitation of heparin.45 In pedicled flaps, venous catheterization has been described as a superior alternative to leech therapy, leading to improved outcomes and lower rates of complications.⁴⁶ Many questions remain regarding the best form of chemical anticoagulation, the depth of the surgically created bleeding wound, as well as whether intermittent versus constant suction is required for optimal outcomes.

CONCLUSIONS

Medicinal leeches are an FDA-approved therapy for the treatment of venous congestion in graft tissue and should be considered for nonoperative tissue salvage in plastic surgery patients. Leeches can provide a sufficient venous outlet until flap neovascularization occurs when applied appropriately. Patients undergoing hirudotherapy should be monitored and treated for severe complications such as infection and anemia. More research is necessary to evaluate the marginal benefit of medicinal leeches in settings of venous congestion and to provide an accurate and current risk–benefit assessment for their use. Jeffrey E. Janis, MD, FACS Department of Plastic Surgery The Ohio State University Wexner Medical Center 915 Olentangy River Road, Suite 2100 Columbus, OH 43212 E-mail: jeffrey.janis@osumc.edu

REFERENCES

- Singh AP. Medicinal leech therapy (hirudotherapy): a brief overview. *Complement Ther Clin Pract.* 2010;16:213–215.
- Abdualkader AM, Ghawi AM, Alaama M, et al. Leech therapeutic applications. *Indian J Pharm Sci.* 2013;75:127–137.
- Whitaker IS, Rao J, Izadi D, et al. Historical article: hirudo medicinalis: ancient origins of, and trends in the use of medicinal leeches throughout history. *Br J Oral Maxillofac Surg.* 2004;42:133–137.
- Mory RN, Mindell D, Bloom DA. The leech and the physician: biology, etymology, and medical practice with hirudinea medicinalis. *World J Surg*. 2000;24:878–883.
- Cherniack EP. Bugs as drugs, part two: worms, leeches, scorpions, snails, ticks, centipedes, and spiders. *Altern Med Rev.* 2011;16:50–58.
- Wilmer A, Slater K, Yip J, et al. The role of leech water sampling in choice of prophylactic antibiotics in medical leech therapy. *Microsurgery*. 2013;33:301–304.
- Kubo T, Yano K, Hosokawa K. Management of flaps with compromised venous outflow in head and neck microsurgical reconstruction. *Microsurgery*. 2002;22:391–395.
- Basci D, Gosman A. "Basics of flaps." In Janis JE (Ed) Essentials of Plastic Surgery. 2nd ed. 2014; 40.
- 9. Wells MD, Manktelow RT, Boyd JB, et al. The medical leech: an old treatment revisited. *Microsurgery*. 1993;14:183–186.
- Müller C, Haase M, Lemke S, et al. Hirudins and hirudin-like factors in hirudinidae: implications for function and phylogenetic relationships. *Parasitol Res.* 2017;116:313–325.
- Sig AK, Guney M, Uskudar Guclu A, et al. Medicinal leech therapy-an overall perspective. *Integr Med Res.* 2017;6:337–343.
- Müller C, Mescke K, Liebig S, et al. More than just one: multiplicity of hirudins and hirudin-like factors in the medicinal leech, hirudo medicinalis. *Mol Genet Genomics*. 2016;291:227–240.
- Whitaker IS, Oboumarzouk O, Rozen WM, et al. The efficacy of medicinal leeches in plastic and reconstructive surgery: a systematic review of 277 reported clinical cases. *Microsurgery*. 2012;32:240–250.
- Cornejo A, Shammas RL, Poveromo LP, et al. Institutional outcomes of leech therapy for venous congestion in 87 patients. J *Reconstr Microsurg*. 2017;33:612–618.
- **15.** Rothenberger J, Petersen W, Schaller HE, et al. Determining the appropriate number and duration of leech therapy in congested tissues using tissue spectrophotometry and laser Doppler flowmetry. *Wound Repair Regen.* 2016;24:1023–1029.
- Freeman M, Carney M, Matatov T, et al. Leech (hirudo medicinalis) therapy for the treatment of nipple-areolar complex congestion following breast reduction. *Eplasty*. 2015;15:ic45.
- Vural E, Key JM. Complications, salvage, and enhancement of local flaps in facial reconstruction. *Otolaryngol Clin North Am.* 2001;34:739–51, vi.
- Angel MF, Mellow CG, Knight KR, et al. Secondary ischemia time in rodents: contrasting complete pedicle interruption with venous obstruction. *Plast Reconstr Surg*. 1990;85:789–93; discussion 794.
- Elyassi AR, Terres J, Rowshan HH. Medicinal leech therapy on head and neck patients: a review of literature and proposed protocol. Oral Surg Oral Med Oral Pathol Oral Radiol. 2013;116:e167–e172.
- Reynolds A, OBoyle C. Nurses' experiences of leech therapy in plastic and reconstructive surgery. *Br J Nurs*. 2016;25:729–733.

- Whitaker IS, Josty IC, Hawkins S, et al. Medicinal leeches and the microsurgeon: a four-year study, clinical series and risk benefit review. *Microsurgery*. 2011;31:281–287.
- Azari K, Fisher C. A simple device for the application of medicinal leeches. *Plast Reconstr Surg*. 2008;122:168e–169e.
- Jagannathan M, Barthwal V, Devale M. Aesthetic and effective leech application. *Plast Reconstr Surg.* 2009;124:338; author reply 338–338; author reply 340.
- Viviano SL, Hahn E Jr, Lee ES, et al. The leech condo: an innovative approach to containing leeches on a congested flap. *Eplasty*. 2015;15:ic21.
- 25. Tan O, Atik B, Koseoglu B. An easy and safe method to apply leeches on flaps: the leech cage. *Plast Reconstr Surg.* 2004;113:466–467.
- Davila VJ, Hoppe IC, Landi R, et al. The effect of anchoring sutures on medicinal leech mortality. *Eplasty*. 2009;9:e29.
- Granzow JW, Armstrong MB, Panthaki ZJ. A simple method for the control of medicinal leeches. *J Reconstr Microsurg*. 2004;20:461–462.
- Soucacos PN, Beris AE, Malizos KN, et al. Successful treatment of venous congestion in free skin flaps using medical leeches. *Microsurgery*. 1994;15:496–501.
- 29. Mumcuoglu KY. Recommendations for the use of leeches in reconstructive plastic surgery. *Evid Based Complement Alternat Med.* 2014;2014:205929.
- Anthony JP, Lineaweaver WC, Davis JW Jr, et al. Quantitative fluorimetric effects of leeching on a replanted ear. *Microsurgery*. 1989;10:167–169.
- 31. Chepeha DB, Nussenbaum B, Bradford CR, et al. Leech therapy for patients with surgically unsalvageable venous obstruction after revascularized free tissue transfer. *Arch Otolaryngol Head Neck Surg.* 2002;128:960–965.
- Rajic AJ, Deleyiannis FW. Determining the duration of leech therapy in the treatment of acute venous congestion in prefabricated free flaps. *Plast Reconstr Surg.* 2016;137:495e–496e.
- 33. Joslin J, Biondich A, Walker K, et al. A comprehensive review of hirudiniasis: from historic uses of leeches to modern treatments of their bites. *Wilderness Environ Med.* 2017;28:355–361.
- Zengin S, Yarbil P, Kilic H, Al B. Prolonged bleeding due to a medicinal leech bite: another treatment method, primary suture. *BMJ Case Rep.* 2012; pii: bcr0220125759.
- Gileva OS, Mumcuoglu KY. "Hirudotherapy". In Grassberger M, Sherman RA, Gileva OS, Kim CMH, and Mumcuoglu KY (Eds). Biotherapy—History, Principles and Practice: A Practical Guide to the Diagnosis and Treatment of Disease Using Living Organisms. 2013; 31–76.
- Herlin C, Bertheuil N, Bekara F, et al. Leech therapy in flap salvage: systematic review and practical recommendations. *Ann Chir Plast Esthet*. 2017;62:e1–e13.
- Graf J, Kikuchi Y, Rio RV. Leeches and their microbiota: naturally simple symbiosis models. *Trends Microbiol*. 2006;14:365–371.
- Butt AM, Ismail A, Lawson-Smith M, et al. Leech therapy for the treatment of venous congestion in flaps, digital re-plants and revascularizations - A two-year review from A regional centre. J Ayub Med Coll Abbottabad. 2016;28:219–223.
- Bibbo C, Fritsche T, Stemper M, et al. Flap infection associated with medicinal leeches in reconstructive surgery: two new drugresistant organisms. *J Reconstr Microsurg.* 2013;29:457–460.
- 40. Boughalmi M, Pagnier I, Aherfi S, et al. First isolation of a giant virus from wild hirudo medicinalis leech: mimiviridae isolation in hirudo medicinalis. *Viruses*. 2013;5:2920–2930.
- von Rheinbaben F, Riebe O, Koehnlein J, et al. Viral infection risks for patients using the finished product hirudo verbana (medicinal leech). *Parasitol Res.* 2014;113:4199–4205.
- 42. Litwinowicz A, Blaszkowska J. Preventing infective complications following leech therapy: elimination of symbiotic aeromonas

spp. From the intestine of hirudo verbana using antibiotic feeding. *Surg Infect (Larchmt)*. 2014;15:757–762.

- **43.** Bauters T, Buyle F, Blot S, et al. Prophylactic use of levofloxacin during medicinal leech therapy. *Int J Clin Pharm.* 2014;36:995–999.
- Pannucci CJ, Nelson JA, Chung CU, et al. Medicinal leeches for surgically uncorrectable venous congestion after free flap breast reconstruction. *Microsurgery*. 2014;34:522–526.
- **45.** Azzopardi EA, Whitaker IS, Rozen WM, et al. Chemical and mechanical alternatives to leech therapy: a systematic review and critical appraisal. *J Reconstr Microsurg.* 2011;27:481–486.
- 46. Mozafari N, Ghazisaidi MR, Hosseini SN, et al. Comparisons of medicinal leech therapy with venous catheterization in the treatment of venous congestion of the sural flap. *Microsurgery*. 2011;31:36–40.